Fossa rhomboidea (Sagittalschnitt)



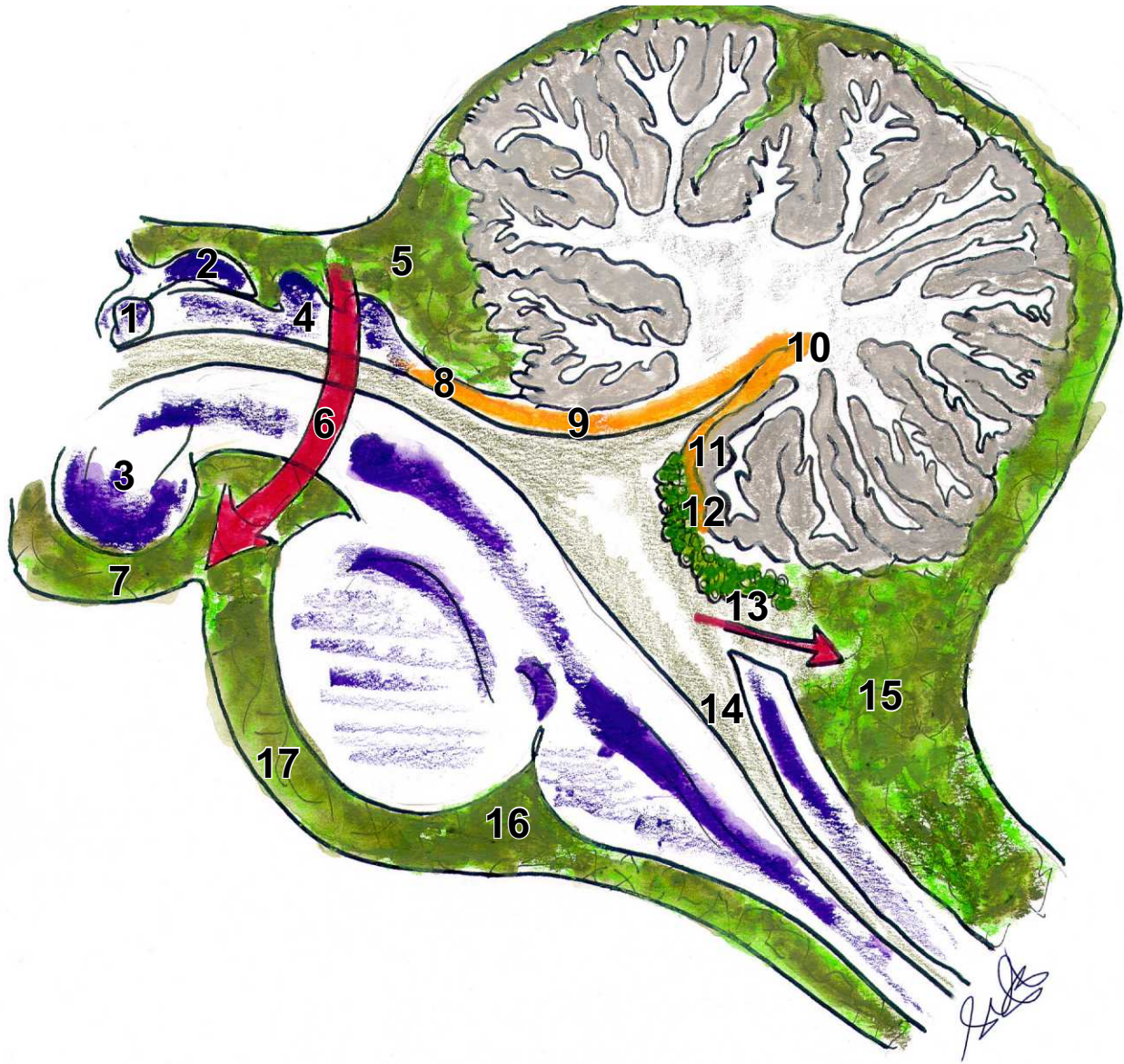

Fossa rhomboidea (Sagittalschnitt)

1. Commissura post.
2. Corpus pineale
3. Corpus mamillare
4. Lamina quadrigemina
5. Cisterna venae magnae (Galenii)
6. Cisterna ambiens
7. Cisterna fossae interpeduncularis
8. Frenulum veli medullaris sup.
9. Velum medullaris sup.
10. Fastigium cerebelli
11. Velum medullaris inf.
12. Plexus choroideus ventriculi quartii
13. Apertura mediana ventriculi quartii (Magendi)
14. Canalis centralis
15. Cisterna cerebellomedullaris
16. Cisterna pontomedullaris
17. Cisterna pontis medialis